Feline Full Mouth Radiograph Set
Cadaver, Domestic Short Hair - Unknown Age, Sex, and Origin

Right



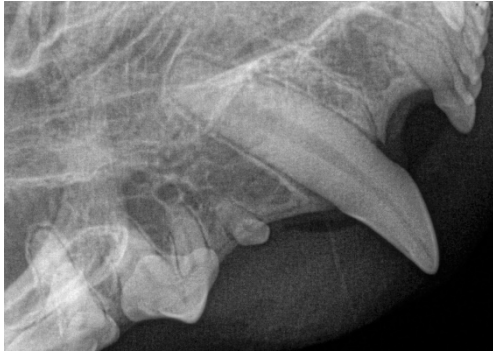

104 Lateral

Origin



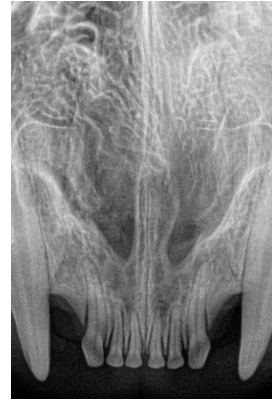

103 - 203

Left



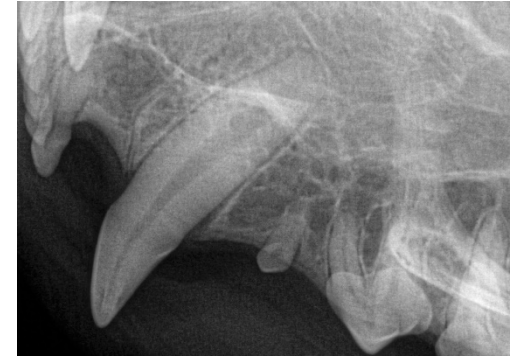

204 Lateral



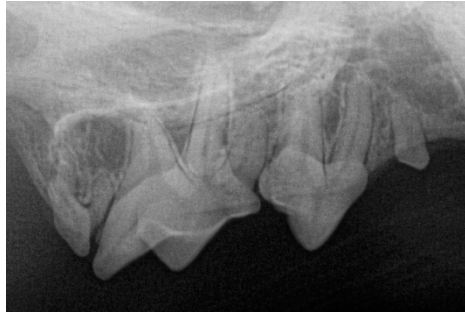

106-109 Extra-oral



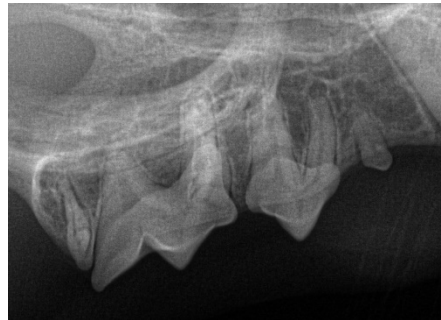

106-109



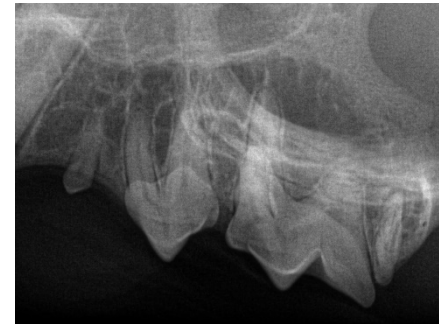

206-209



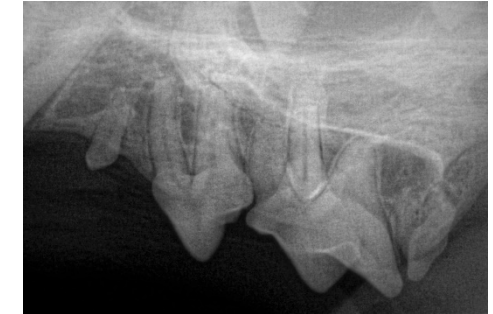

206-209 Extra-oral View



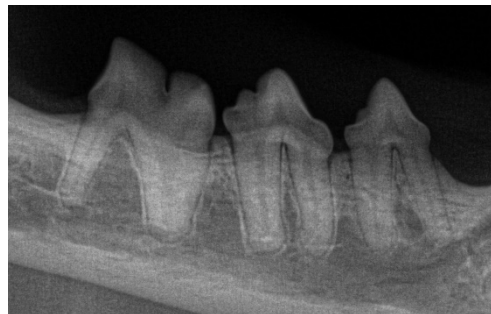

407 - 409



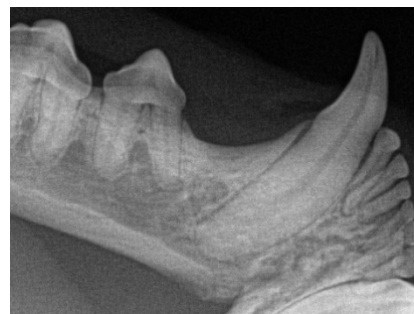

404 Lateral



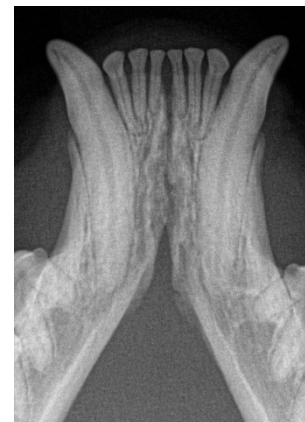

304-404



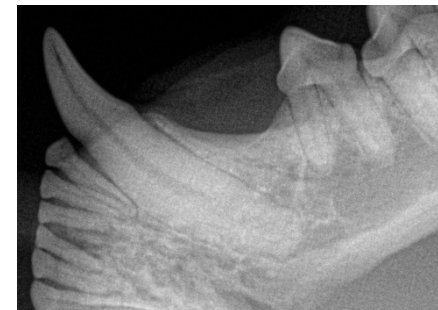

304 Lateral



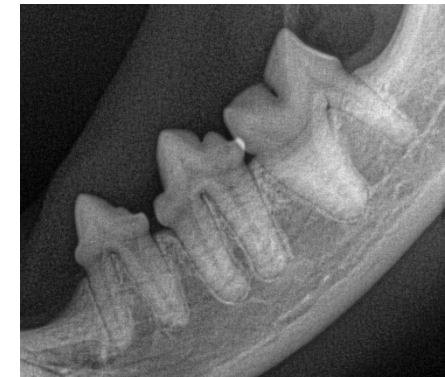

307 - 309